THE NET THE NET THE A THOU THE PERSON OF MITTERS ARE THE STATE OF THE PERSON OF MITTERS ARE THE STATE OF THE	AGE SEX SSM (Sponsor)	WARD/GLINIC	REGISTER NO.
00436-124	EXAMINATION REQUESTED	Was SF 619-8 for mulliple	· caame;
00130-421 1	SKULL X-TOW	(4 views)	
CCB: 08-13-1950	1 -11041	(10,000)	1251 551 551 5 11 5 11 5 11 5 11 5 11 5
FMC ROCHESTER, MN	Dr. Stone		TELEPHÔNE NO.
OCATION OF MEDICAL RECORPS		ATE REQUESTED	PREGNANT
'l@		<u>71-15-48</u>	YES NO
PECIFIC REASON(S) FOR REQUEST (Complaints and finding			`
looking for Foriga	<b>Dodies</b>		
<b>v</b>			
		ATE OF TRANSCRIPTIO	N (Month, day, year)
1-11-92	7/22/92 dd=	07/22/92 de:	07/22/92 148
ADIOLOGIC MEPORT			
ACIOLOGIC ALPOAT  In the lateral views there are	pear to be cluste	rs of puncta	te radiopaque
In the lateral views there appropriately hodies. Sowever, in the	pear to be cluste	rs of puncta- ions no radio	te radiopaque paqua foreign
ADIOLOGIC ALPOAT  In the lateral views there are	pear to be cluste ne frontal project ndation would be t	rs of puncta- ions no radio	te radiopaque paque foreign
In the lateral views there appropriately foreign bodies. However, in the bodies are identified. Recomme	pear to be cluste ne frontal project ndation would be t	rs of puncta- ions no radio	te radiopaque paque foreign
In the lateral views there appropriately foreign bodies. However, in the bodies are identified. Recomme	pear to be cluste ne frontal project ndation would be t	rs of puncta- ions no radio	te radiopaque paque foreign
In the lateral views there appropriately foreign bodies. However, in the bodies are identified. Recomme	pear to be cluste ne frontal project ndation would be t	rs of puncta- ions no radio	te radiopaque paque foreign
In the lateral views there appropriately foreign bodies. However, in the bodies are identified. Recomme	pear to be cluste ne frontal project ndation would be t	rs of puncta- ions no radio	te radiopaque paque foreign
In the lateral views there appropriately foreign bodies. However, in the bodies are identified. Recomme	pear to be cluste ne frontal project ndation would be t	rs of punctations no radio repeat a la	te radiopaque paque foreign teral view to
In the lateral views there appropriately foreign bodies. However, in the bodies are identified. Recomme	pear to be cluste ne frontal project ndation would be t	rs of puncta- ions no radio	te radiopaque paque foreign teral view to

X-ray of John Gregory Lambros skull showing punctate radiopaque foreign bodies.



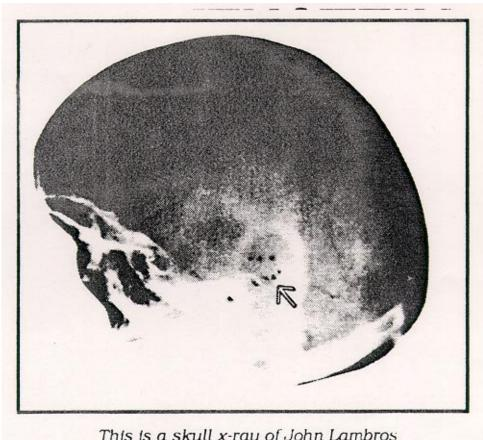

This is a skull x-ray of John Lambros